RBOL

## Revista Brasileira de Odontologia Legal - RBOL

ISSN 2359-3466

http://www.portalabol.com.br/rbol

#### Forensic odontology

# ARE DENTAL CHARTS (ODONTOGRAMS) OBSOLETE RECORDS FOR COMPARATIVE DENTAL ANALYSIS?

## Os odontogramas são registros obsoletos para uma análise dental comparativa?

#### Scheila MÂNICA<sup>1</sup>.

1. PhD, Senior Lecturer in Forensic Odontology, Centre for Forensic and Legal Medicine and Dentistry, University of Dundee, Scotland, United Kingdom.

#### Information about the manuscript:

Received: January 29, 2024 Accepted: February 23, 2024 **Contact author:** Prof. PhD. Scheila Mânica. Centre for Forensic and Legal Medicine and Dentistry Dental School, level 7, Dundee, Scotland, UK. E-mail: <u>s.manica@dundee.ac.uk</u>.

#### ABSTRACT

This communication aims to briefly present the importance of dental charts (odontograms) in the comparative dental analysis for human identification considering the time elapsed between its introduction and the current use in times of rapid technological changes in Dentistry. Future discussions about the rank of importance amongst the different types of dental records are necessary.

#### **KEYWORDS**

Forensic dentistry; Human identification; Dental chart.

#### INTRODUCTION

In 1840, the history of dentistry and photography began when the first dental school was opened and operated by a dentist turned photographer<sup>1</sup>. Twenty-one years after, Adolf Zsigmondy created the first tooth notation system to designate the position of teeth in the mouth. This would facilitate the recording of oral status, diagnosis and treatment plan in the form of dental charts. Over the years, other systems would be available in several styles of charts such as anatomic, geometric, and numeric coding system that could be recorded manually and much later, also digitally<sup>2</sup>. In 1895, the X-ray would be discovered accidentally by a German scientist named Dr. Wilhelm Conrad Röntgen, with great consequences to the diagnostic treatment in Medicine and Dentistry, including diagnosis and recording<sup>3</sup>.

An average set of dental records include medical and dental history; clinical examination comprised of written records, charting, dental casts, photographs and radiographs; diagnosis; treatment plan; and documentation of informed consent<sup>4</sup>. Some include limitations, for instance, dental charting and dentists' notes are highly subjective forms of data because they are a written representation of the opinion of the dentist as to a person's oral status as opposed to radiographs and photographs which are a pictorial representation of the oral status and are less subject to human error<sup>5</sup>.

Forensic dentists need to be supplied of antemortem dental data of individuals to perform comparative dental analysis. This analysis is undertaken to determine whether the postmortem findings are in agreement with the provided antemortem data, in order to achieve a positive identification<sup>6</sup>. Nowadays, antemortem data including images such as radiographs, computerized tomography (CT) data and three-dimensional (3D) scans are considered more reliable than written dental charts and odontogram7. The aim of this brief communication is to challenge the importance of dental charts in the comparative dental analysis due to the advancements in Dentistry and Forensic Odontology.

## CHALLENGES IN THE INTERPRETATION OF DENTAL CHARTS

Dental chartings are expected to be provided to forensic dentists even though they are prone to human error<sup>5</sup>. Forensic dentists might be facing the task of deciphering difficult handwriting, making sense of codes, abbreviations and symbols and notations which very often may be nearly illegible or incomplete. Also, interpretation of the large variety of tooth nomenclature and dental charting systems used throughout the world are labourintensive during disaster victim identification operations<sup>8</sup>. The use of codes and symbols tend to be counterproductive as dentists can use their own particular coding systems and the variety of dental charting software are tailored to meet the requirements of individual dental practices or companies<sup>9</sup>.

Considering restorative treatment, the incorrect registration of dental restoration is one of the most common errors; there is often confusion when noting down the extension of a filling from the occlusal surface onto buccal/lingual or mesial/distal surfaces8. A British study found that 44% of dental charts of 1128 patients were inaccurate: dental charts had too many teeth charted and other had too few (5% each); dentists would fail to record amalgam restorations and tooth-coloured restorations (13% and 18% respectively); other charts had amalgam and toothcoloured restoration surfaces incorrectly recorded (5% and 9% respectively). For 7.5% of charts, amalgams were charted but not actually present<sup>10</sup>. Considering number of teeth, supernumerary teeth and absence of teeth might not be recorded by some dentists or other ones may use the incorrect tooth number for the absent tooth<sup>8</sup>.

### RECEIVING DATA COMPOSED OF RADIOGRAPHS

In Dentistry, imaging methods such as intra-oral periapical X-rays and cone beam computed tomography have become mandatory with the need for more precise diagnostic tools<sup>11</sup>. Intra-oral and extra-oral dental radiographs objectively display anatomic and pathologic features that are not visible to the naked eye<sup>12</sup>. Also, internal anatomical features may be assessed such as root morphology, canal, trabecular bone pattern, and sinus radiographic outlines.

Moreover, the shape of the restorations is unique in the radiographs<sup>13</sup> because not always the dentist chart the extension of the filling on dental charts and they would be shown only on the outer surface. A reduced number of forensic odontologists would be confident enough to depend solely on non-radiographic records<sup>14</sup>. Their importance is highlighted by the guidelines for human identification such as the American Board of Forensic Odontology (ABFO), in which the radiographic assessment of the victim is encouraged despite the condition of the cadaver<sup>15</sup>. In New South Wales, Australia, forensic dentists can only confirm an identification if antemortem radiographs are available for the case<sup>16</sup>.

Digital dental photography is important for the accurate recording of the clinical manifestations of the oral cavity<sup>17</sup>. It is well-known that accurate and wellmaintained records and appropriate communication skills provide a step forward in quality dental treatment and good dentistry<sup>18</sup>. interdisciplinary Moreover, protographs show the colour of dental materials, which is impossible for dental casts or radiographs (only the density of metallic or non-metallic fillings). During the dental autopsy the ante-mortem photographs of the smile and selfies can be compared with the post-mortem images of the dentition as supplementary dental antemortem evidence<sup>19</sup>.

#### A SIMPLE DIAGRAM

A diagram (Figure 1) was created by the author to highlight the advantages of photographic and radiographic imaging. Needless to say, that the dentists will use their own cognitive skill during the examination. First, the use of different instruments during the examination by the dentist will dictate the quality of information registered. Second, when dentists compile a dental charting, the findings are the result of their interpretation according to their own knowledge and judgement. It is important to note that the photographs and radiographs taken will be interpretated as well, however, the pictorial image can be interpretated at a later stage by the same dentist, other dentists in case of referrals and by the forensic dentist in case of human identification. For this reason, possible mistakes made during the interpretation of images could be found and amended by the re-assessment of the images.

Various fields of dentistry use 3D imaging to aid diagnosis, in treatment planning and appliance construction. Modern techniques using virtual 3D images are continually evolving<sup>20</sup>. In human identification, the application of 3D imaging was used for selfies and tooth reconstruction<sup>21,22</sup>; however, forensic dentists have yet to address the comparative analysis between 2D (twodimensional) and 3D (three-dimensional) data in more depth.

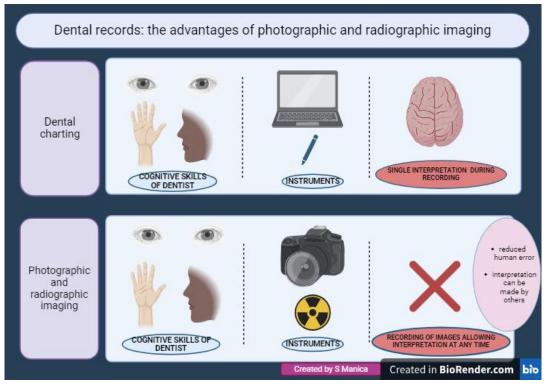

Figure 1. Dental charting X photographic and radiographic imaging.

#### FINAL CONSIDERATIONS

Dental chartings are not dispensable, and they might be the only available dental records; however, further discussion should consider the admissibility of dental charting as the only data or a supplementary data to establish a positive identification by dental means. Moreover, the reduced number of therapeutic treatments will make the comparative dental analysis more labour-intensive when considering more analysis of the anatomical aspect of teeth and bone. In those cases, radiographs and photographs will be indispensable.

#### RESUMO

Esta comunicação tem como objetivo apresentar brevemente a importância dos odontogramas na análise odontológica comparativa para a identificação humana, considerando o tempo decorrido entre sua introdução e o uso atual em tempos de rápidas mudanças tecnológicas na Odontologia. Discussões futuras sobre o grau de importância entre os diferentes tipos de registros odontológicos são necessárias.

#### PALAVRAS-CHAVE

Odontologia legal; Identificação humana; Odontograma.

#### REFERENCES

- 1. Galante DL. History and current use of clinical photography in orthodontics. J Calif Dent Assoc. 2009;37(3):173-4.
- 2. Jaroski-Graf J. Dental Charting: A Standard Approach: Delmar Cengage Learning; 2000.
- 3. Mânica S. Discussing a Forensic Dental Examination of 1861 - A Scientific and

Historic Overview. Dent Hist. 2016;61(1):21-6.

- Charangowda BK. Dental records: An overview. J Forensic Dent Sci. 2010;2(1):5-10.
- Sims CA, Berketa J, Higgins D. Is human identification by dental comparison a scientifically valid process? Science & Justice. 2020;60(5):403-5. <u>https://doi.org/10.1016/j.scijus.2020.05.002</u>

- Sallis C, Mânica S. Comparative dental analysis: should dentists release dental records? Dental Update. 2021;48(2):148-51. <u>https://doi.org/10.12968/denu.2021.48.2.14</u> 8.
- 7. Forrest A. Forensic odontology in DVI: current practice and recent advances. Forensic Sci Res. 2019;4(4):316-30. https://doi.org/10.1080/20961790.2019.167 8710.
- Manica S. A new website to aid the interpretation of antemortem dental records:www.internationaldentalcharts.org. J Forensic Odontostomatol. 2014;32(2):1-7.
- Martínez-Chicón J, Valenzuela A. Usefulness of Forensic Dental Symbols© and Dental Encoder© Database in Forensic Odontology\*. Journal of Forensic Sciences. 2012;57(1):206-11. <u>https://doi.org/10.1111/j.1556-</u> 4029.2011.01965.x.
- 10. Brown NL, Jephcote VEL. Inaccurate Dental Charting in an Audit of 1128 General Dental Practice Records. Dent Update. 2017;44(3):254-6, 9-60. <u>https://doi.org/10.12968/denu.2017.44.3.25</u> <u>4</u>.
- Shah N, Bansal N, Logani A. Recent advances in imaging technologies in dentistry. World J Radiol. 2014;6(10):794-807. <u>https://doi.org/10.4329/wjr.v6.i10.794</u>.
- 12. Gorza L, Mânica S. Accuracy of dental identification of individuals with unrestored permanent teeth by visual comparison with radiographs of mixed dentition. Forensic Sci Int. 2018;289:337-43. https://doi.org/0.1016/j.forsciint.2018.06.00 4.
- Selvarason T. Significance of restorations in forensic identification. J Forensic Dent Sci. 2014;6(3):207-9.
- 14. Chiam SL. A note on digital dental radiography in forensic odontology. J Forensic Dent Sci. 2014;6(3):197-201.
- Khan MA, Franco A, Mânica S. Experts' opinion on the importance of therapeutic features for dental human identification using intraoral radiographs. Forensic Imaging. 2023;32:200531. https://doi.org/10.1016/j.fri.2022.200531.
- Higgins D, James H. Classifications used by Australian forensic odontologists in identification reports. J Forensic Odontostomatol. 2006;24(2):32-5.
- 17. Casaglia A, Dominics P DE, Arcuri L, Gargari M, Ottria L. Dental photography today. Part 1: basic concepts. Oral Implantol (Rome). 2015;8(4):122-9. <u>https://doi.org/10.11138/orl/2015.8.4.122</u>.
- Sawhney S, Kundabala M, Shetty N, Thomas M. Patient record and communication in interdisciplinary

dentistry. Journal of Interdisciplinary Dentistry. 2014;4(2):62-5. https://doi.org/10.4103/2229-5194.142934.

- Naidu D, Franco A, Mânica S. Exploring the use of selfies in human identification. J Forensic Leg Med. 2022;85:102293. <u>https://doi.org/10.1016/j.jflm.2021.102293</u>.
- Ireland AJ, McNamara C, Clover MJ, House K, Wenger N, Barbour ME, et al. 3D surface imaging in dentistry – what we are looking at. British Dental Journal. 2008;205(7):387-92. https://doi.org/10.1038/sj.bdj.2008.845.
- Reesu GV, Brown NL. Application of 3D imaging and selfies in forensic dental identification. J Forensic Leg Med. 2022;89:102354. https://doi.org/10.1016/j.jflm.2022.102354.
- 22. Naumovich SS, Naumovich SA, VG. Three-dimensional Goncharenko reconstruction of teeth and jaws based on segmentation of CT images usina watershed transformation. Dentomaxillofac Radiol. 2015: 44(4):20140313. https://doi.org/10.1259/dmfr.20140313.